Cas cliniques autour de la dermatologie en foetopathologie

Webinar Soffoet 25/09/2020

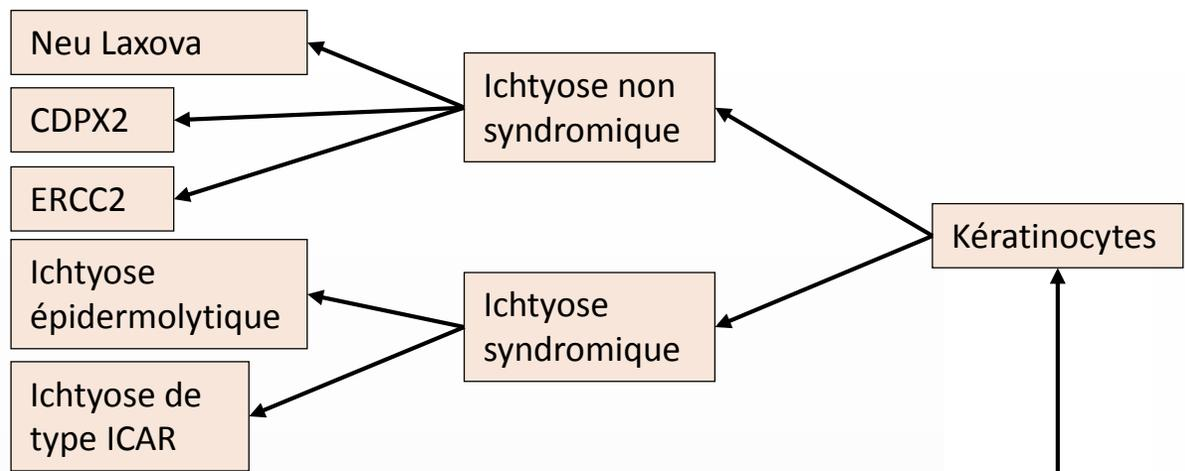

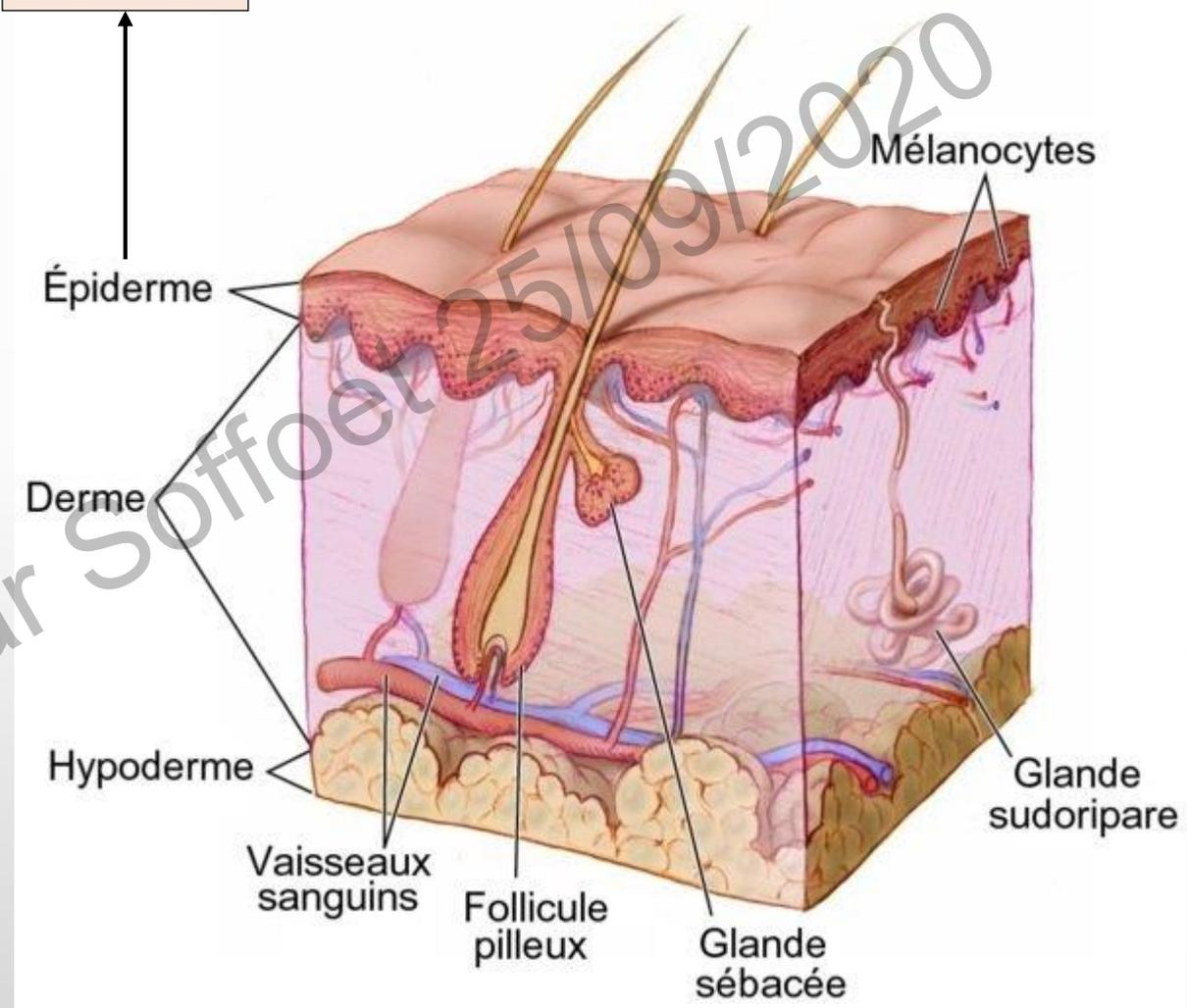

<https://microbiologiemedicale.fr/peau-anatomie/>

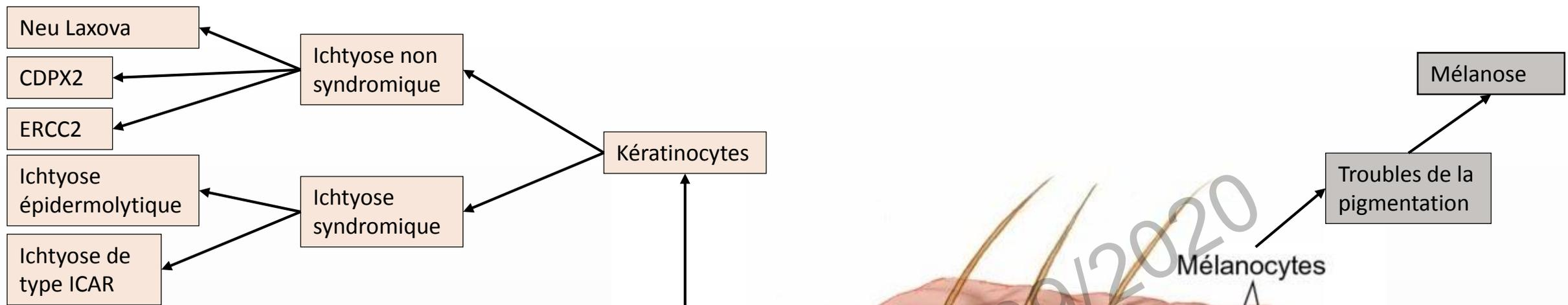

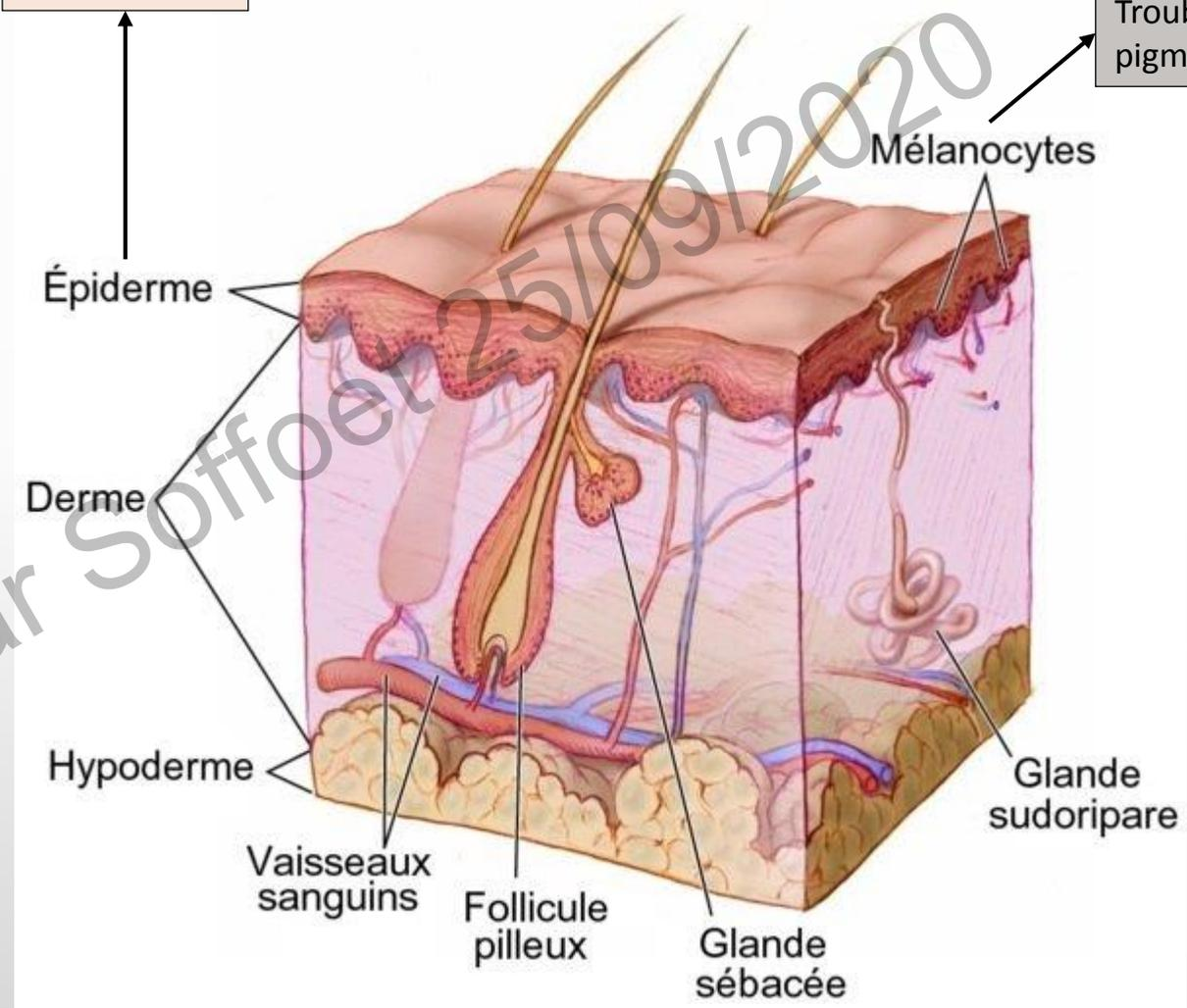

<https://microbiologiemedicale.fr/peau-anatomie/>



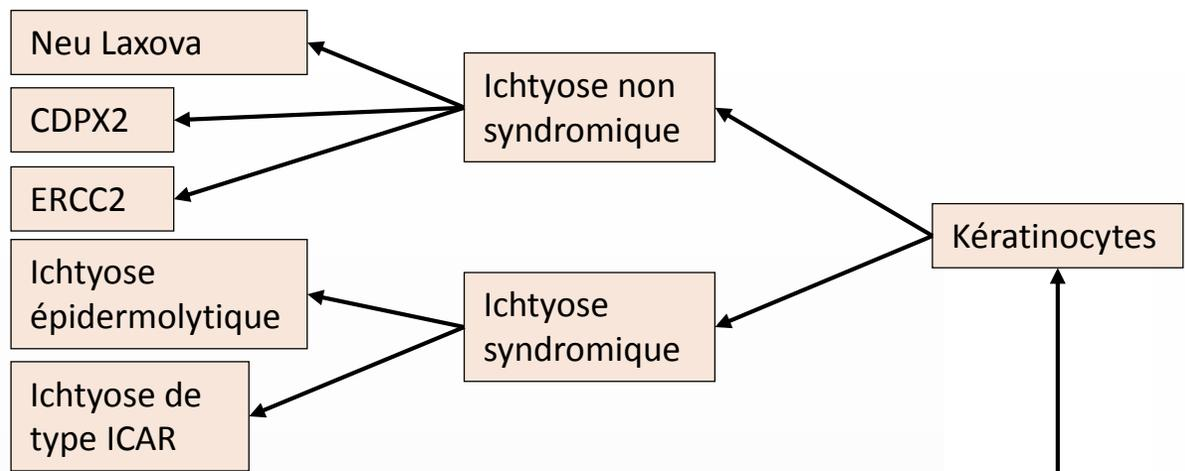

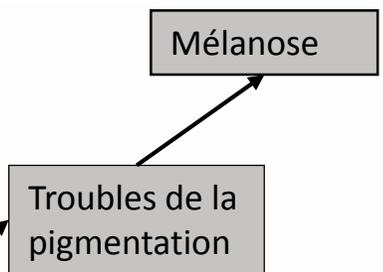

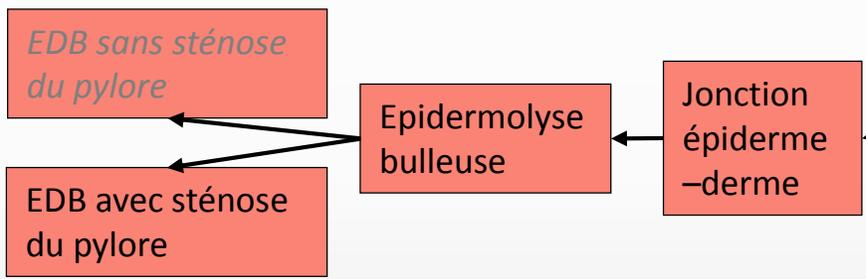

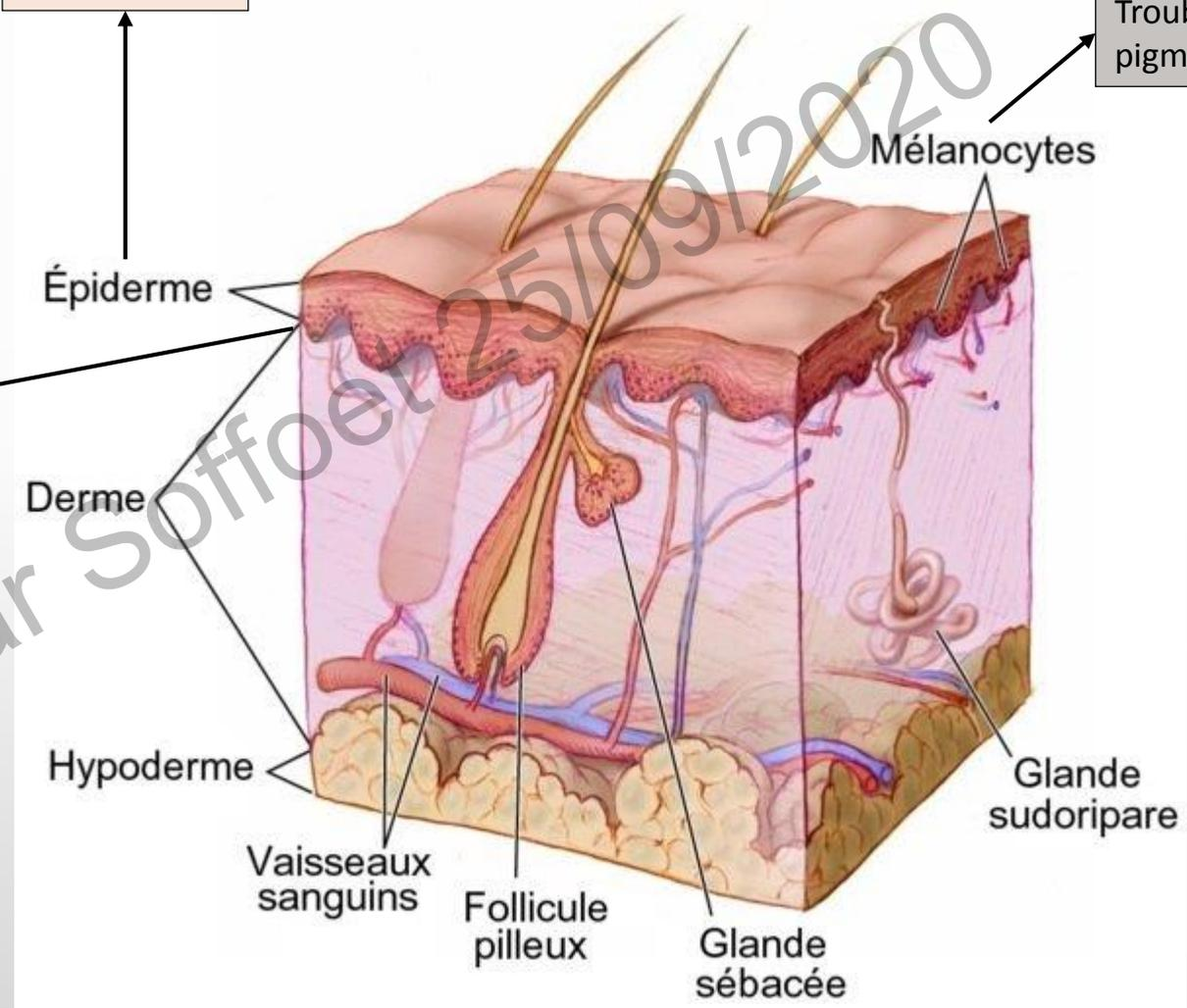

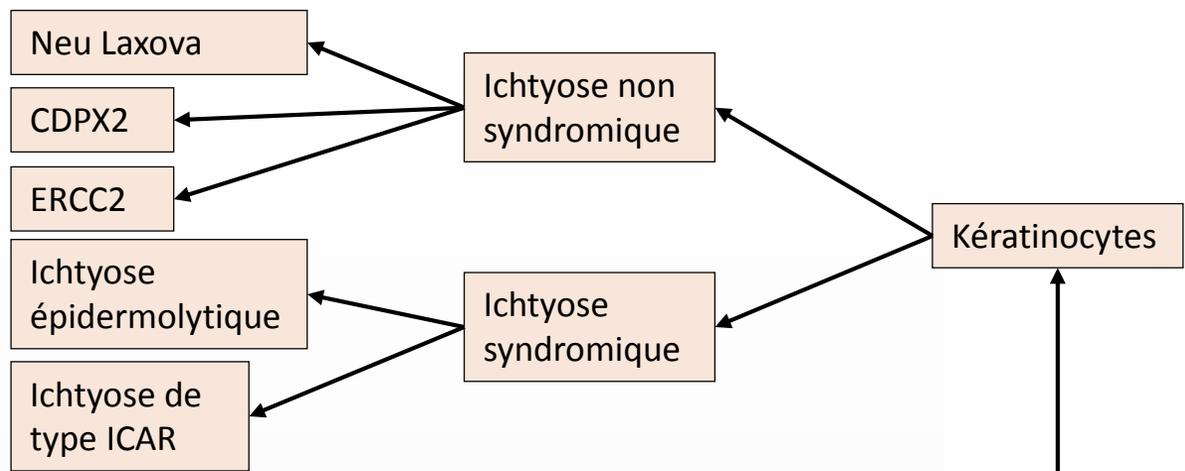

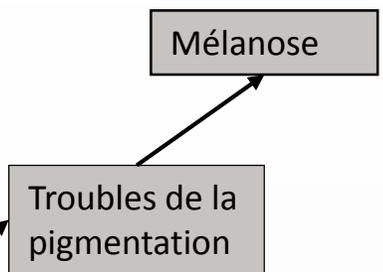

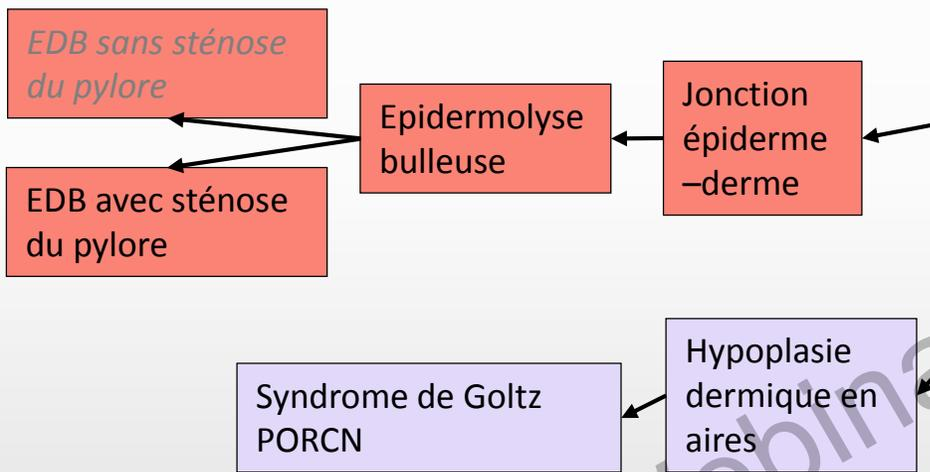

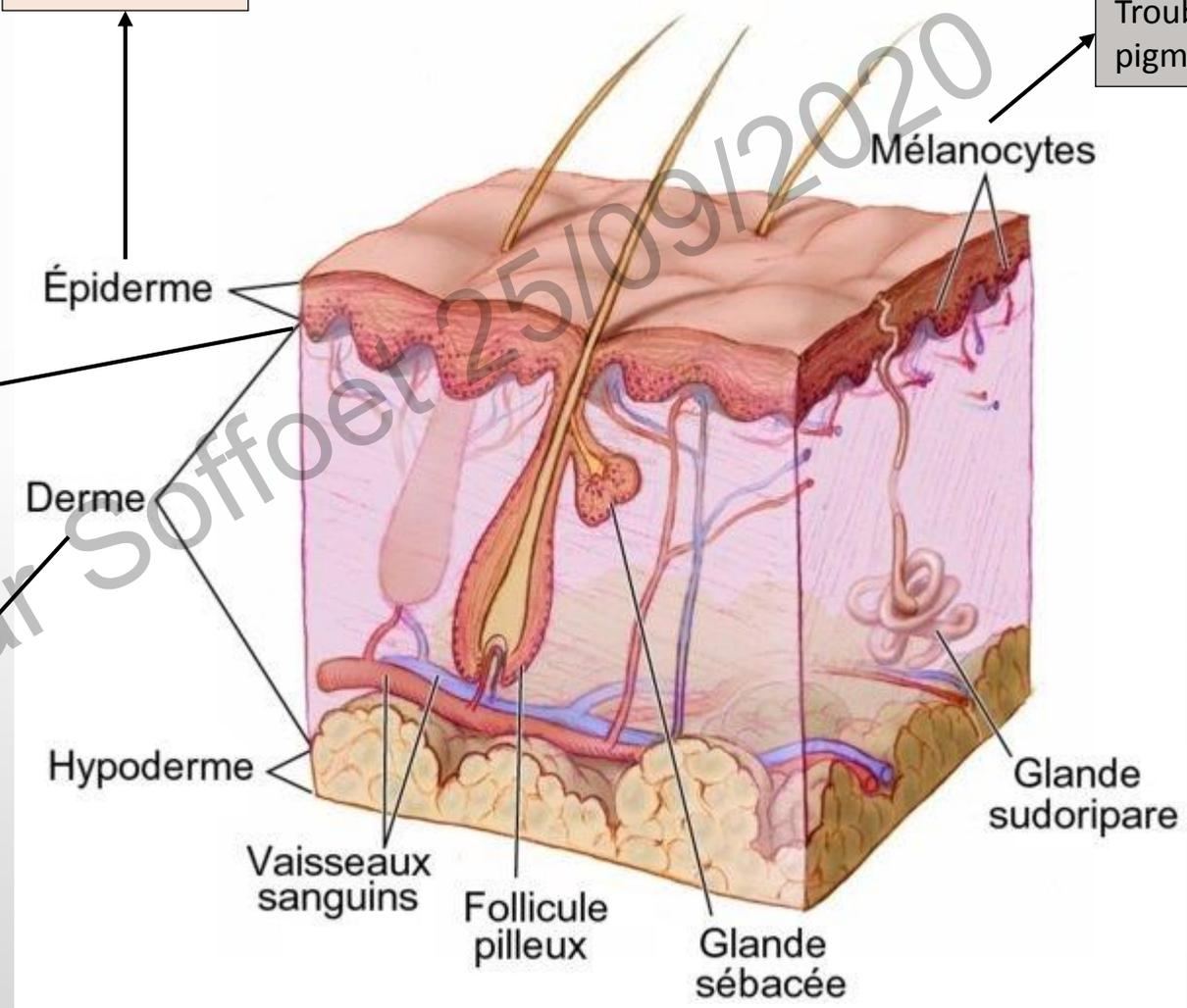

<https://microbiologiemedicale.fr/peau-anatomie/>





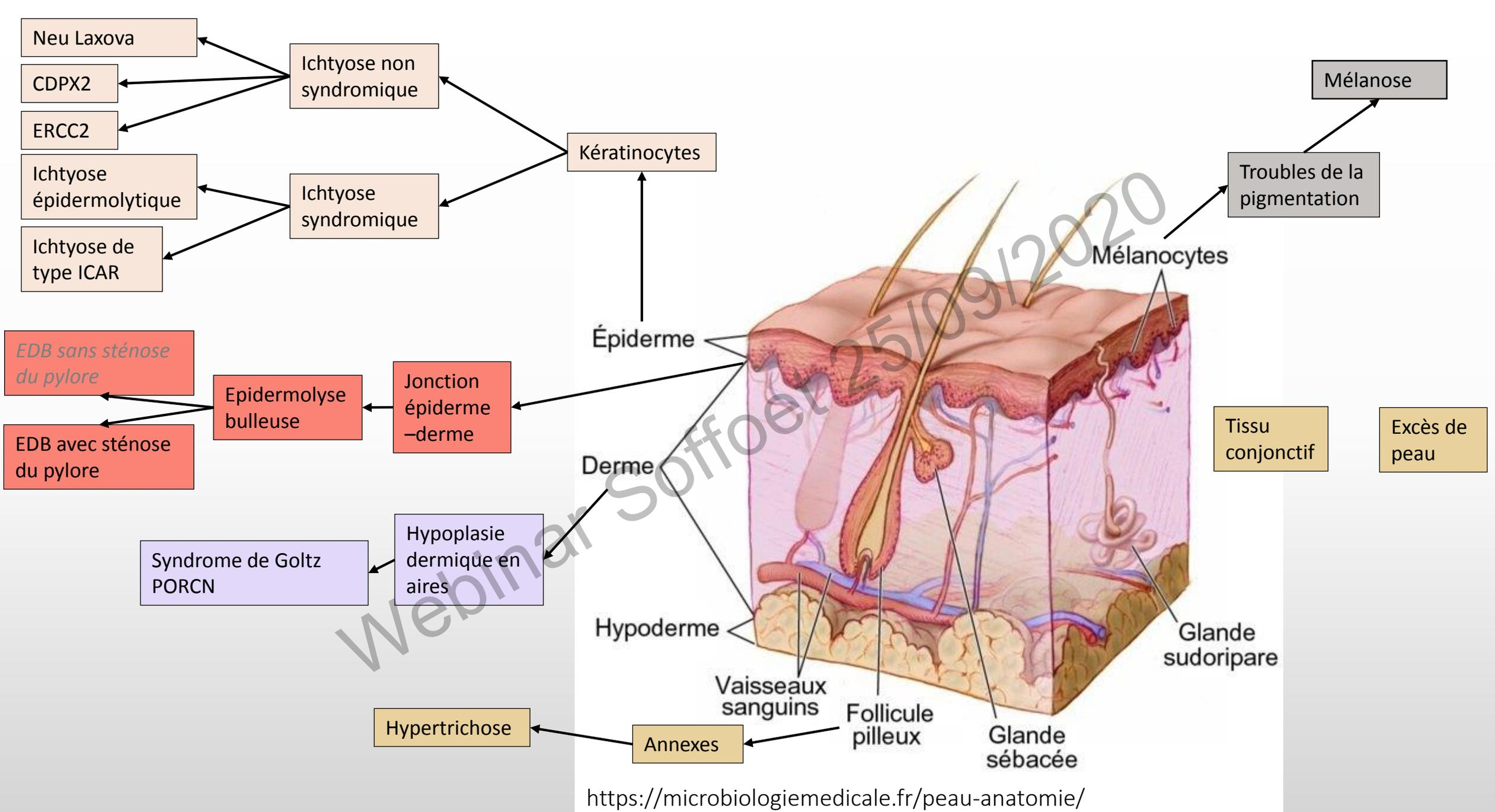

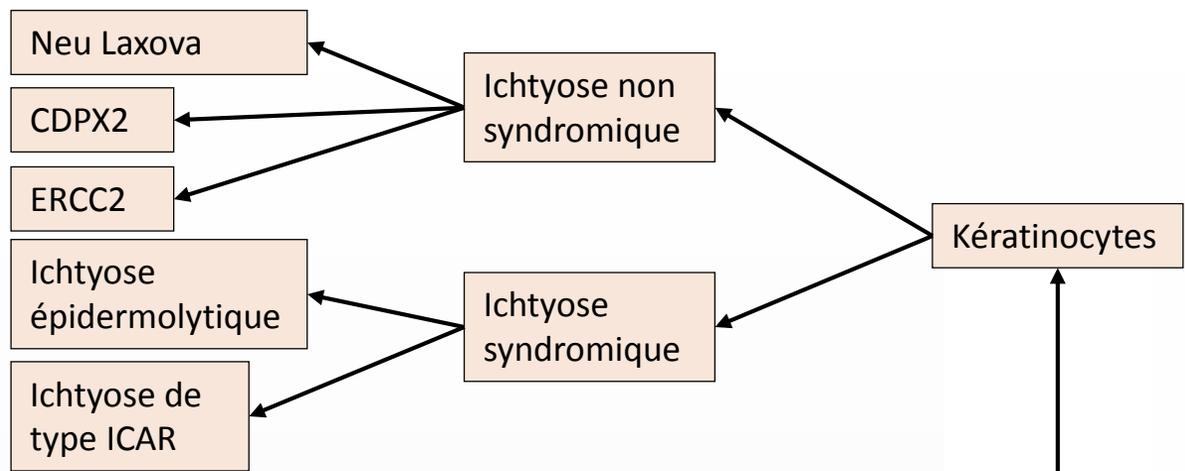

Diagnostics différentiels infectieux :
Candidose



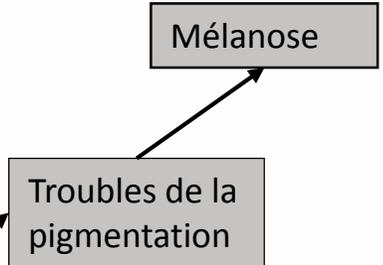

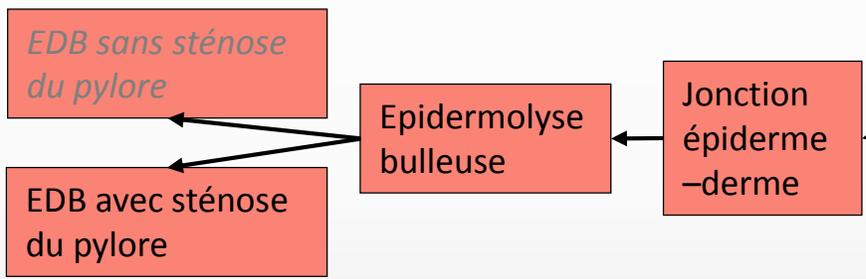

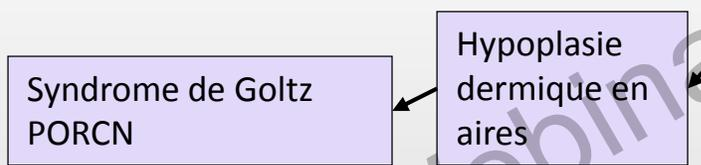

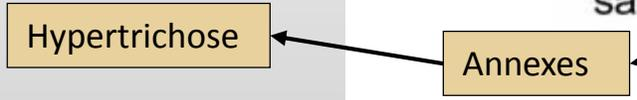

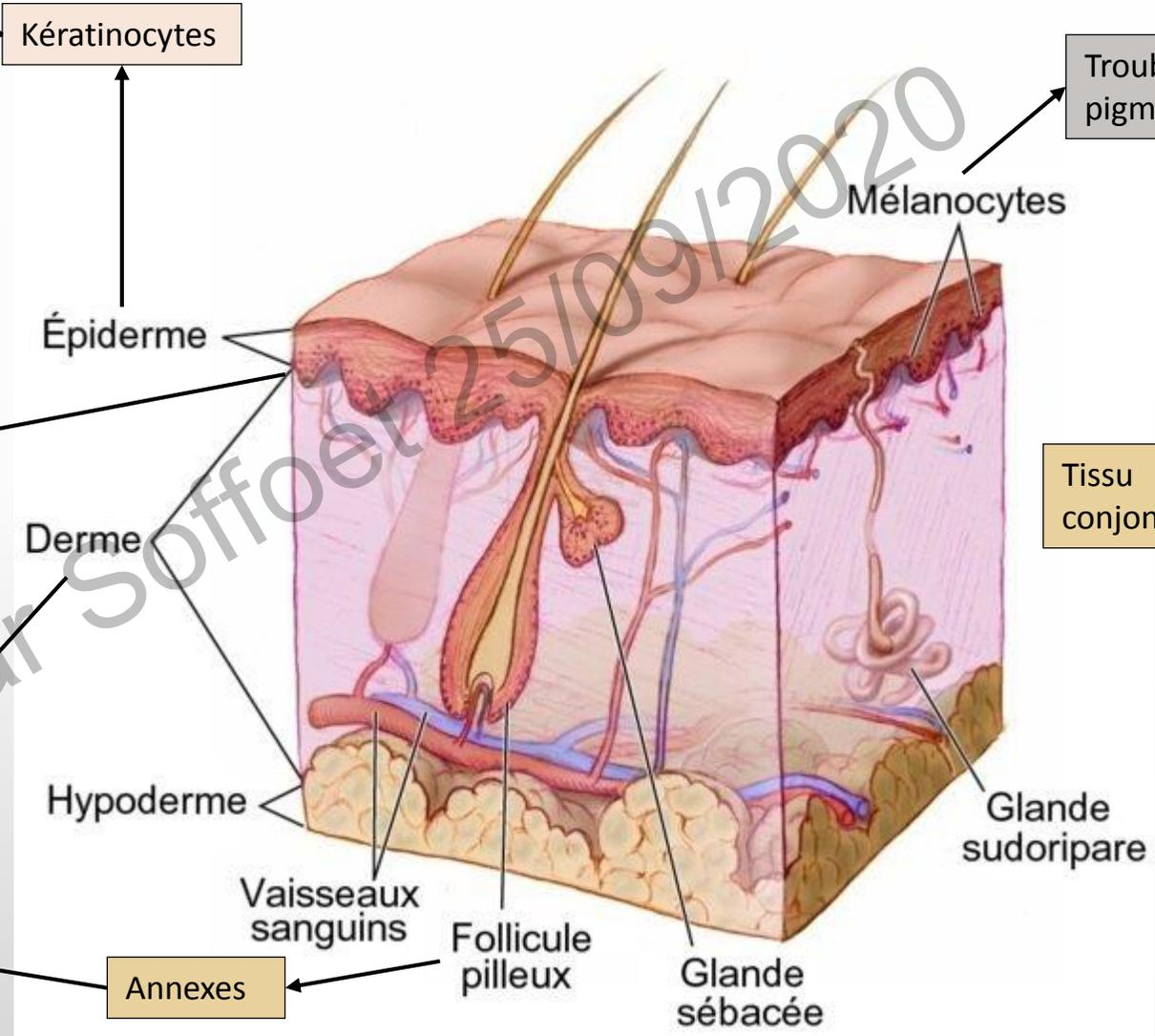

<https://microbiologiemedicale.fr/peau-anatomie/>